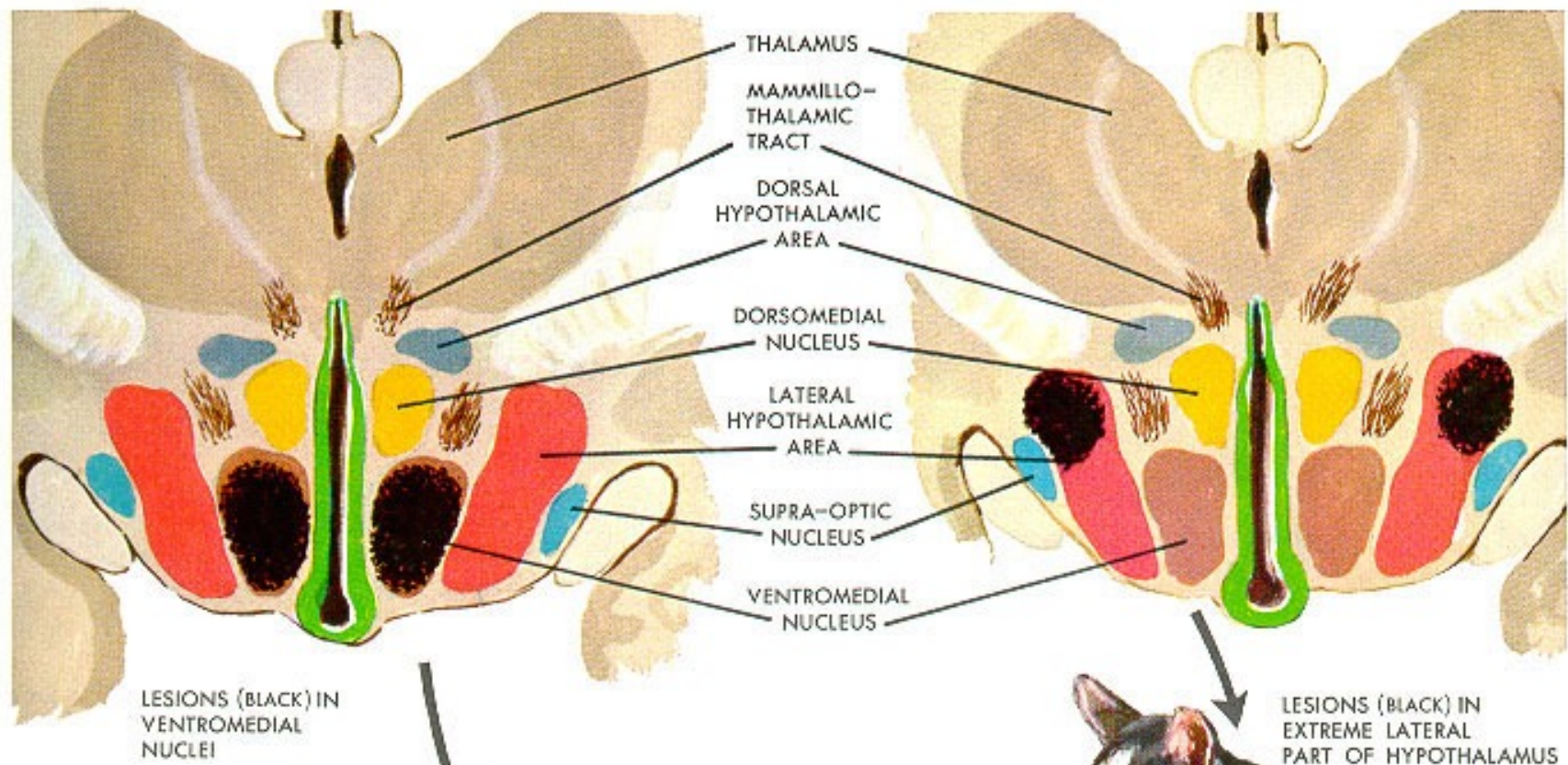




Lesions in
ventromedial nuclei



Voracious
appetite

(a)



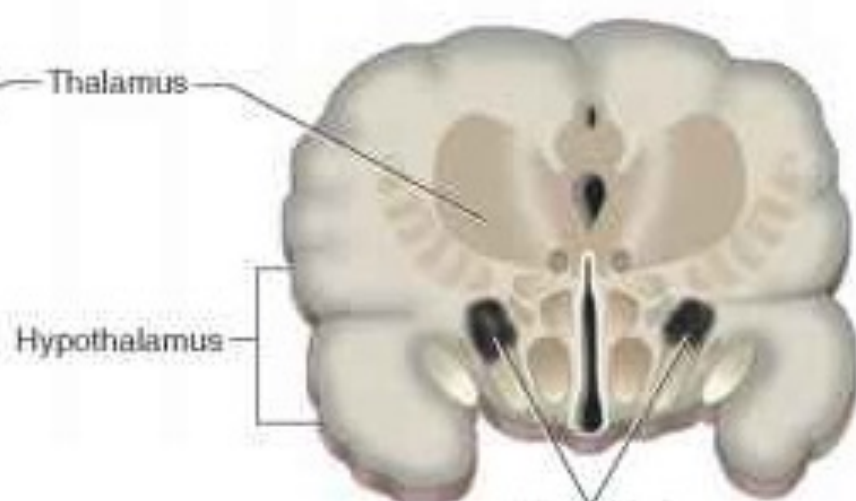

Lesions in
lateral hypothalamus



Loss of
appetite

(b)

